02 MVA

open fractures ISTP e round 9/23

JF 69 yo f, car vs tree 80 km/h

- lower limbs trapped by dashboard 1hr
- LBH 8 pm
- BMI > 35, apixaban, HTN
- hypotensive? 2 PRBC; hypoxic, GCS 14
- mainly lower limb injuries

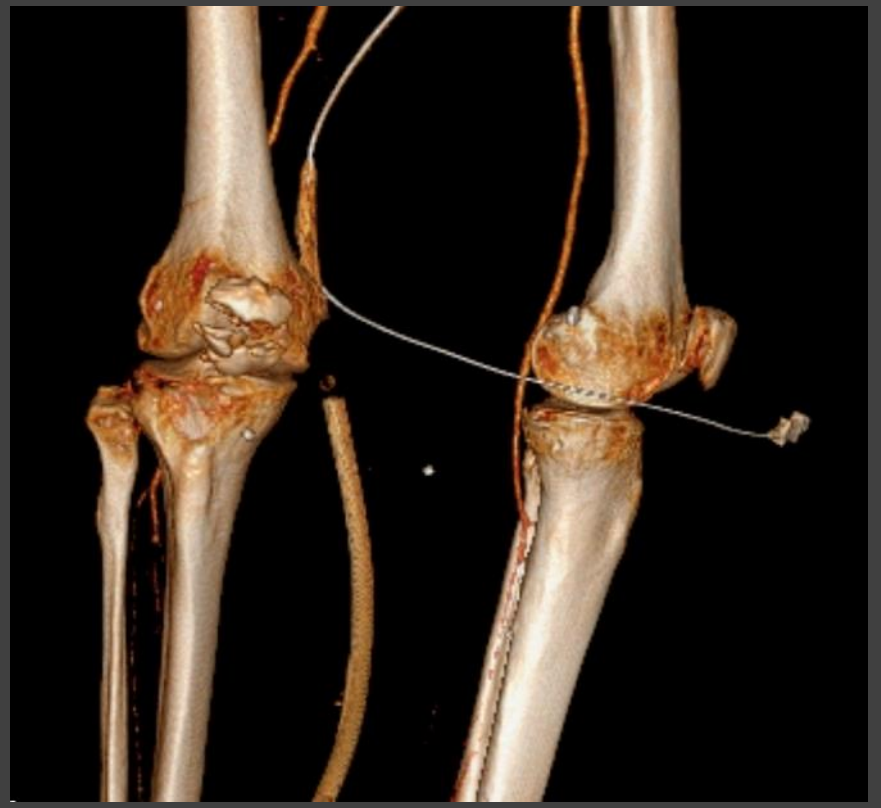
- large lacerations over both knees
- open patella fracture right
- dislocated open ankle fracture left
- femur fracture right
- C7 ; L1 L2 fractures
- right 10th rib








L
F
5



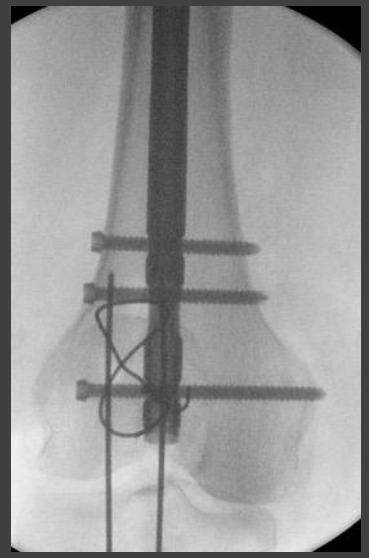



JD



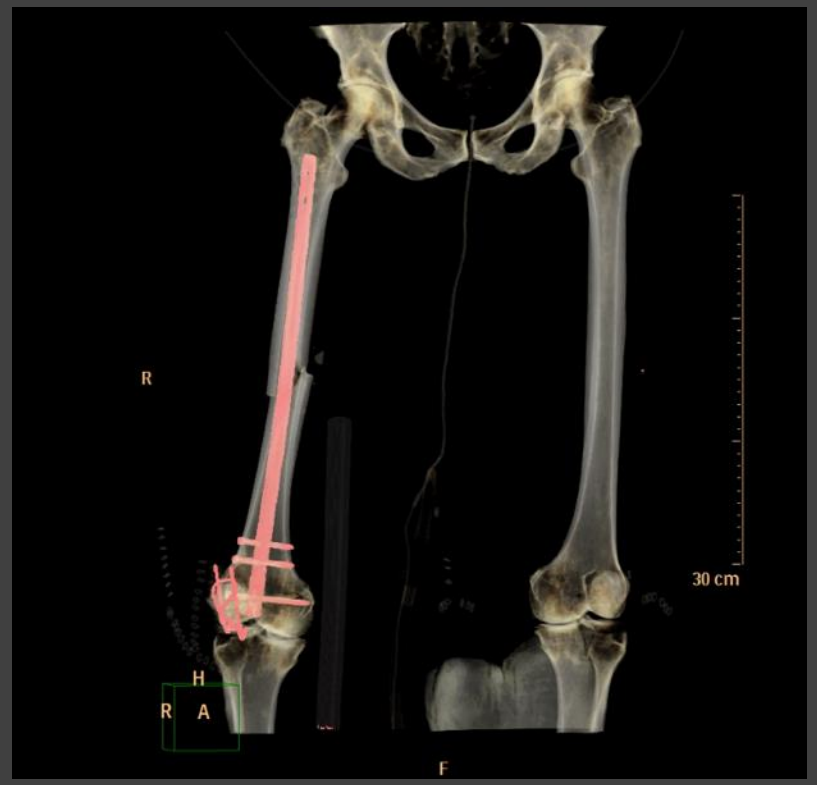


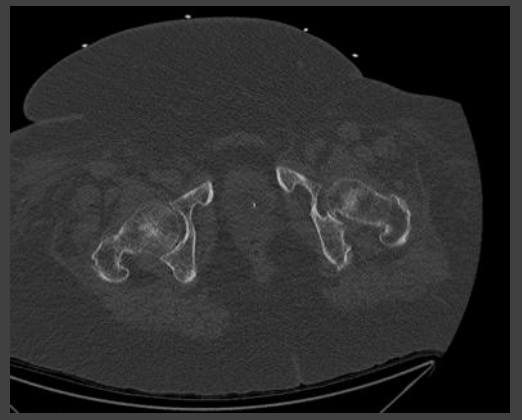


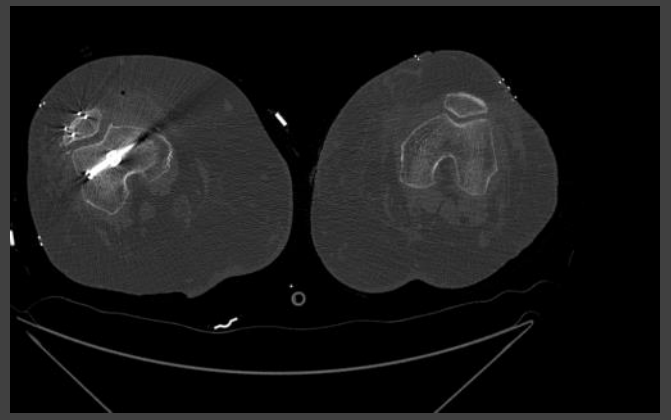







R
30 cm
H
R A
F

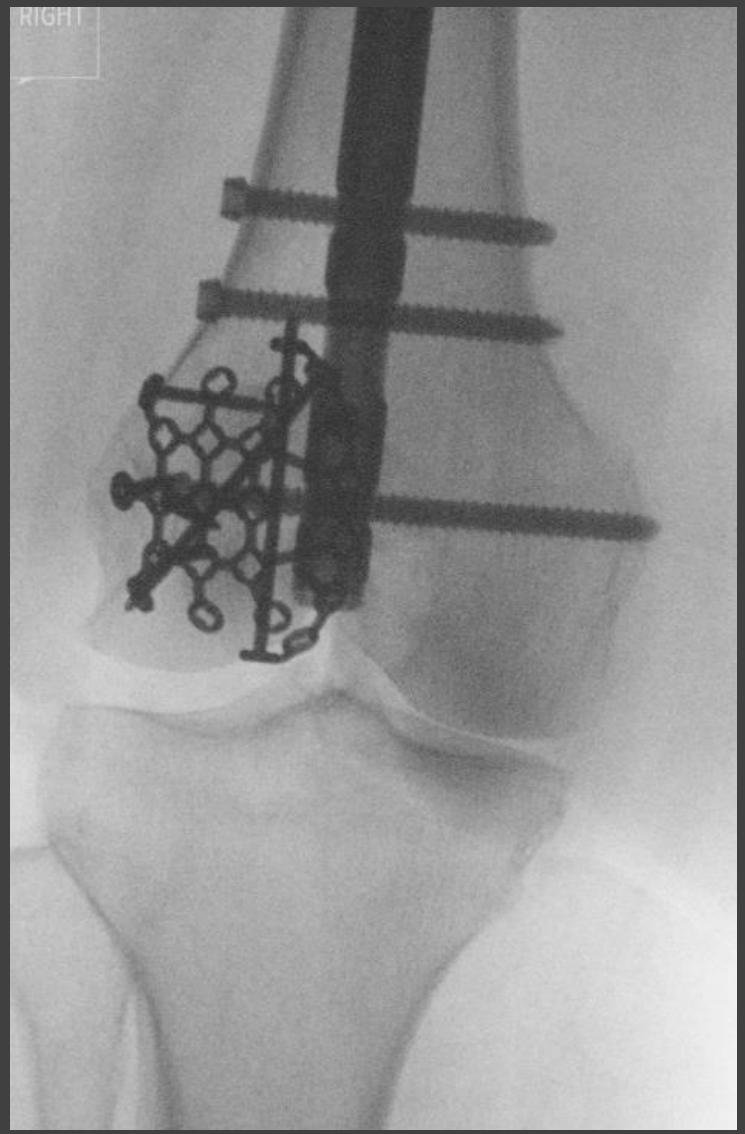


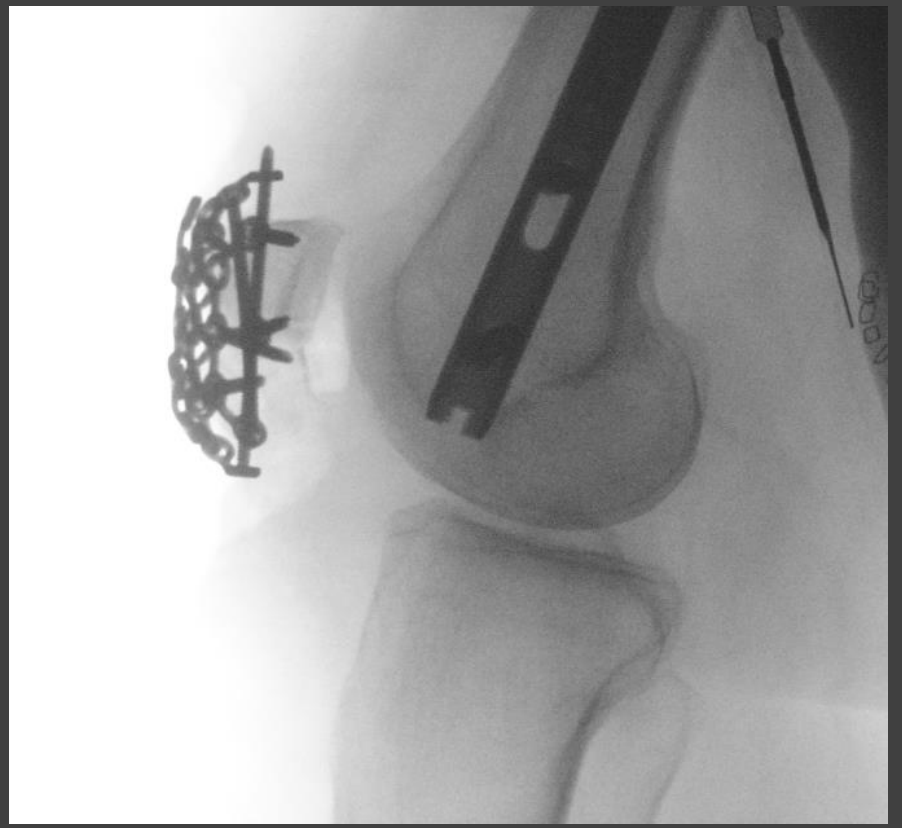



103 (14:14)
1






RIGHT

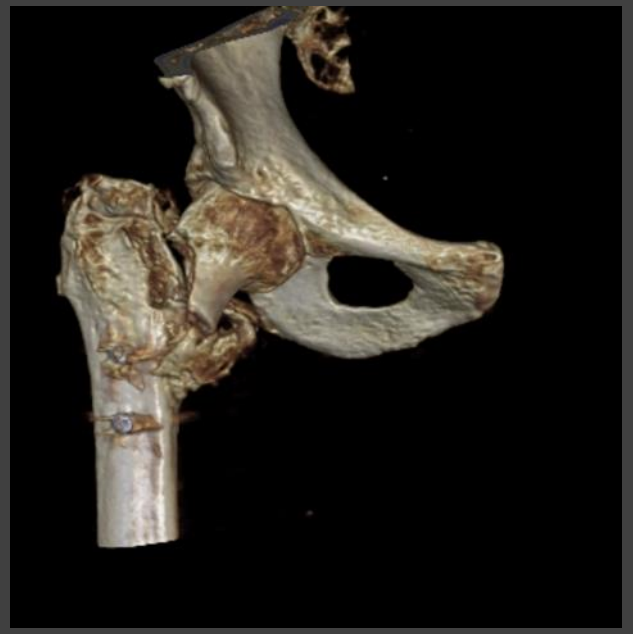






the saga continues





the saga continues

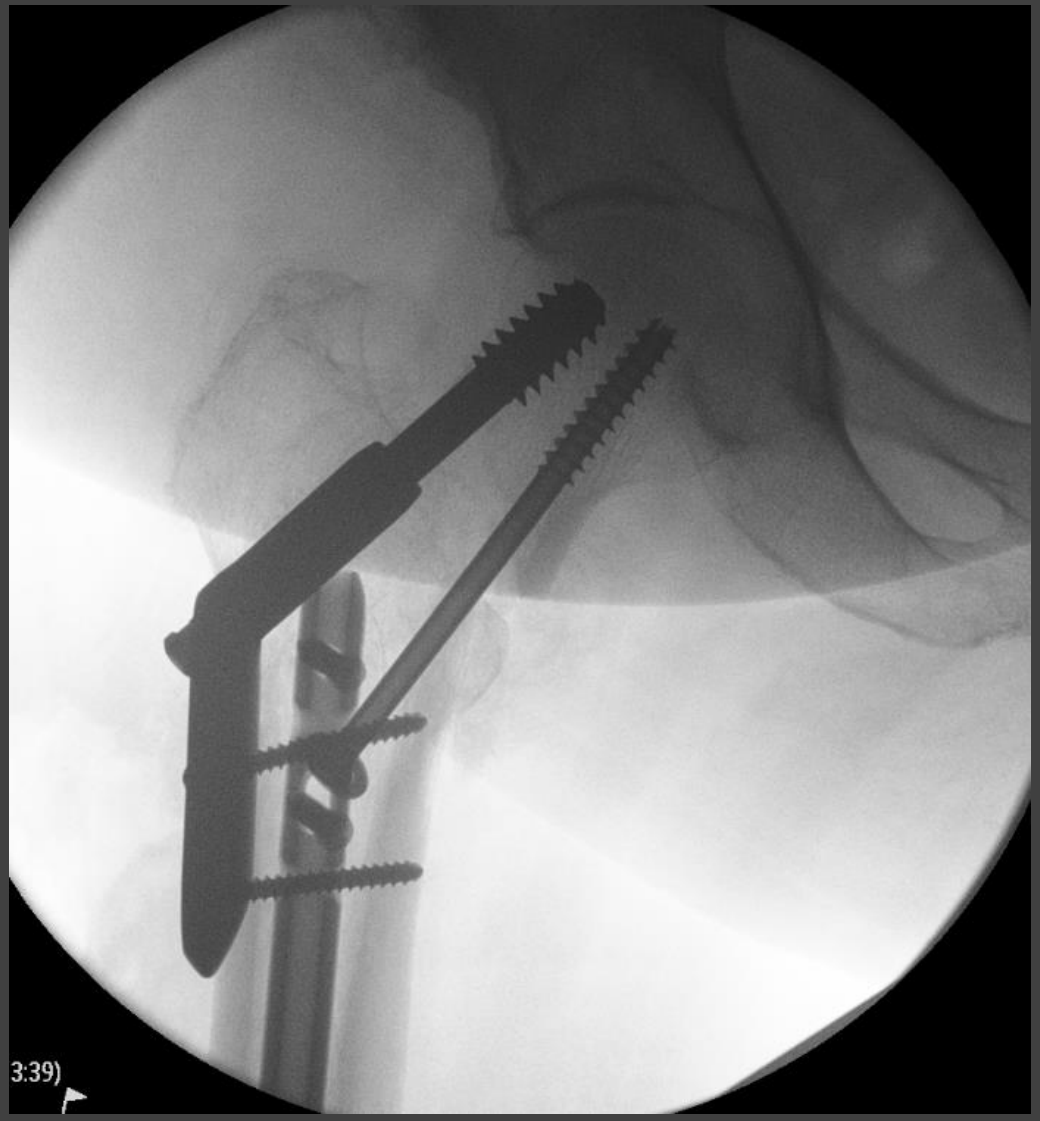
- T2 RF sats 80 % bipap
- infective component
- confused
- CCF

dexmedetomine infusion
IV furosemide, hydrocortisone, magnesium, piperacillin/tazobactam
PO tapentadol, paracetamol, spironolactone
PRN docusate, ipratropium, ondansetron, oxycodone, salbutamol

stabilisation NOF 14 8

effing difficult

not the end of it


3:39)