06 fall

open fractures ISTP e round 9/23

33-year-old man, 2 m fall from ladder

isolated injury

small wound oozing
at back of foot

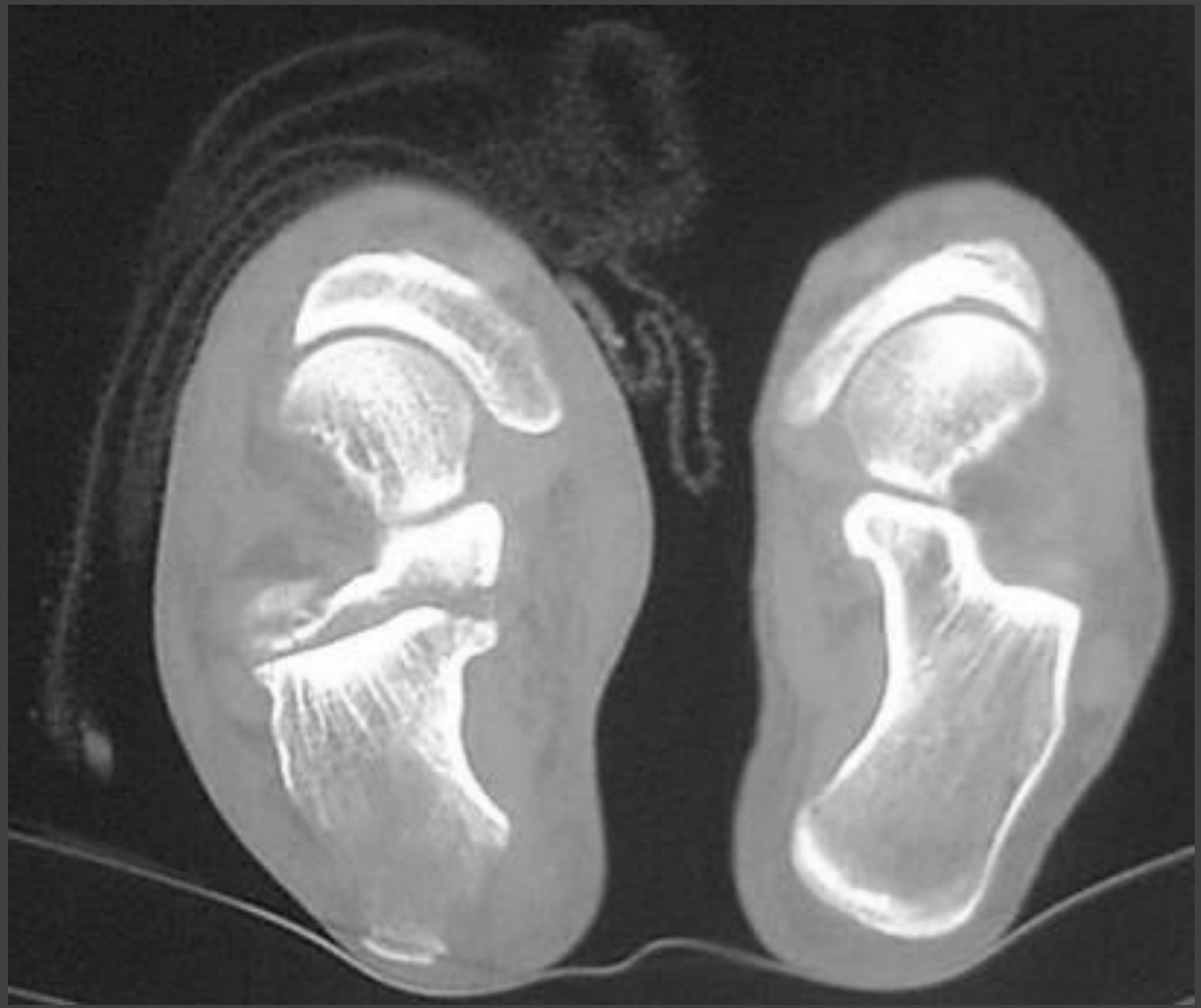
smoker

neurovascular status normal















3 months postoperative

