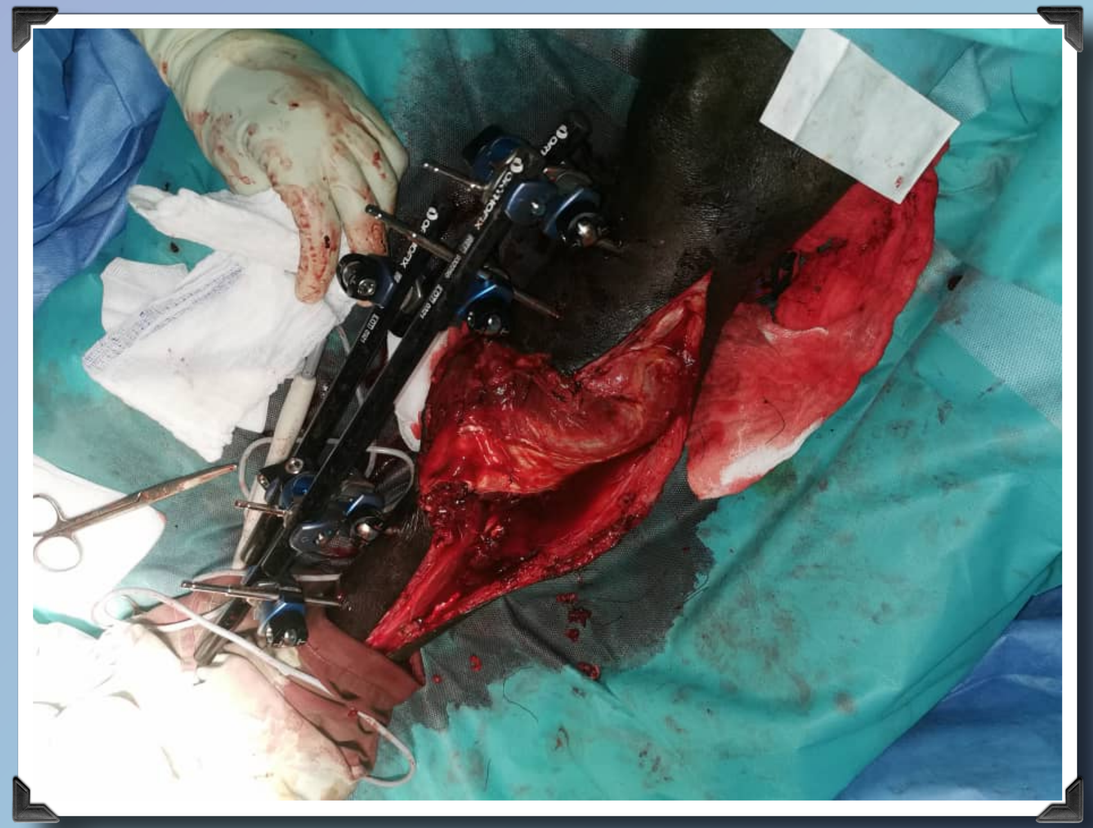
CASE PRESENTATION

NAME: AA
Age: 29 years
Admission Date: 4/02/2024
Admission diagnostic:
Gun Shot Wound in right leg






OPEN
OPEN
OPEN

CASE PRESENTATION

NAME: NT
Age: 19 years
Admission Date: 11/02/2024
Admission diagnostic:
Multiple GSW in chest, left upper limb, head and right thigh







